



# Case Reports in Clinical Radiology

Article in Press

Case Report

# Retroperitoneal homunculus lesion in a newborn male

S. P. Rajesh<sup>1</sup>, Venkatesh Kasi Arunachalam<sup>1</sup>, Kannan Gunasekaran<sup>1</sup>, Kumaran Nagarajan<sup>1</sup>

<sup>1</sup>Department of Radio-diagnosis, Kovai Medical Center and Hospitals, Coimbatore, Tamil Nadu, India.

#### \*Corresponding author:

Venkatesh Kasi Arunachalam, Department of Radio-diagnosis, Kovai Medical Center and Hospitals, Coimbatore, Tamil Nadu, India.

radvenki79@gmail.com

Received: 03 July 2023 Accepted: 01 August 2023 EPub Ahead of Print: 28 October 2023 Published:

#### DOI

10.25259/CRCR\_115\_2023

**Quick Response Code:** 



### **ABSTRACT**

Fetiform teratoma is a rare form of teratoma that resembles a malformed fetus due to highly organized differentiation. Most commonly seen arising from ovaries; however, we present a case of fetiform teratoma in the retroperitoneum in a male fetus. It is a unique case, as age, gender, and location point toward fetus-in-fetu where malignant transformation is highly unlikely. Distinction from fetus-in-fetu is necessitated due to malignant transformation in case of the presence of immature elements within.

Keywords: Fetiform teratoma, Fetus in fetu, Homunculus

#### INTRODUCTION

Fetiform teratomas, also referred to as homunculus, are highly differentiated teratomas resembling a fetus and are uncommonly encountered in the ovaries of women of reproductive age.

### **CASE REPORT**

A 1-month-old male baby presented with abdominal distension with an ultrasound report from another hospital showing a mass lesion in the abdomen. The baby was evaluated with a contrastenhanced computed tomography (CT) abdomen. The CT showed a large heterogeneous intraabdominal mass lesion with both cystic and solid components. The lesion also showed a central fat component and coarse, chunky calcifications. Some areas are ossified and appear as appendicular skeletons [Figure 1]. The solid component enhances post contrast images [Figure 2]. The lesion displaces the bowel loops to the right side of the abdomen and stomach superiorly. Superolaterally, the lesion abuts the inferior surface of the right lobe of the liver. In view of fat components, solid enhancing areas, presence of appendicular skeleton, and absence of axial skeleton-like elements; the possibility of fetiform teratoma was raised. The baby underwent laparotomy with resection of a large retroperitoneal teratoma and was sent for histopathology [Figure 3]. Histopathology from multiple sections of the specimen showed all three germ layers, predominantly of mature glia with choroid plexus type of epithelium. Respiratory mucosa lined tissue, surrounded by smooth muscle with seromucinous glands and cartilage. Gastrointestinal (GI) tract represents the esophagus lined by squamous epithelium, stomach lined by fundic and antral mucosa, and small intestine with villous type of lining epithelium and colonic epithelium with crypts identified and welldeveloped nerve plexus. Multiple tubular bones with evidence of endochondral ossification with hematopoiesis were noted. No immature neuroepithelial elements identified which are essential

This is an open-access article distributed under the terms of the Creative Commons Attribution-Non Commercial-Share Alike 4.0 License, which allows others to remix, transform, and build upon the work non-commercially, as long as the author is credited and the new creations are licensed under the identical terms. ©2023 Published by Scientific Scholar on behalf of Case Reports in Clinical Radiology

to make a diagnosis of immature teratoma. Pathologists concluded it as fetiform teratoma as there was no discernible spinal column present, despite the presence of welldifferentiated GI and respiratory organs as well as bone tissue. Unfortunately, no genetic analyses to determine zygosity were done on this specimen, which could have solved the dilemma in this unique presentation.

#### **DISCUSSION**

Teratoma is a neoplasm that contains two or more germ cell layers. This neoplasm can affect individuals at any age and at

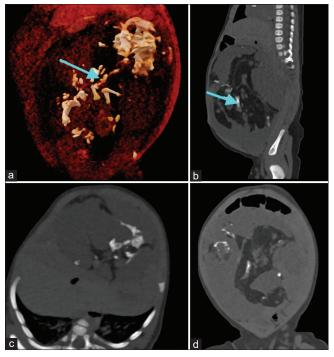

Figure 1: Plain computed tomography scan images of abdomen; (a) Volume rendered technique image shows appendicular skeleton like elements (blue arrow), (b) oblique sagittal shows appendicular skeleton like elements (blue arrow), (c) oblique axial and (d) oblique coronal images of the abdomen.

any location. Therefore, they can have varying presentations. Among the teratoma, sacrococcygeal teratoma is the most common type in neonatal and infancy periods. Teratomas are mainly categorized into two types; mature and immature. Rarely, mature teratoma shows a high degree of differentiation and may resemble a malformed fetus. This type of teratoma is known as fetiform teratoma. Fetiform teratoma is also known as a homunculus. This is distinguished by the presence of a highly differentiated mass that closely resembles a fetus-like organization. Fetiform teratoma most commonly occurs in ovaries. The other uncommon locations include the cecum, retroperitoneum, and sacrococcyx.[1] The most commonly accepted hypothesis is misplaced blastomere and germ cell development.[2] The closest differential diagnosis for this lesion is the fetus-in-fetu. This is a parasitic monozygotic twin, usually found inside the body of a newborn or infant. Fetus-in-fetu occurs one in 500,000 births and they are diagnosed before the age of 18 months. It occurs most commonly in the retroperitoneum. A few features are used to differentiate fetiform teratoma from fetus-in-fetu. Fetiform teratoma typically develops in ovaries in the reproductive age group, whereas fetus-in-fetu is most frequently localized retroperitoneally in infants. Fetus-in-fetu is most commonly noted in males while fetiform teratoma is more commonly noted in females. On imaging, a vertebral column with internal organs is usually seen in the fetus-in-fetu, but not in fetiform teratomas.[3] Both can also be differentiated based on zygosity. At loci where the normal host tissue exhibits heterozygosity, the majority of ovarian teratomas are homozygous. However, the fetus-in-fetu is always genetically identical to their host. Fetus-in-fetus is often benign; however, fetiform teratoma can develop into a malignant tumor. The subsequent crucial differential diagnosis is ectopic pregnancy. Two essential parameters that differentiate fetiform teratoma from ectopic pregnancy are normal blood beta-human chorionic gonadotropin (HCG) levels and the absence of chorionic villus in histopathologic examination.<sup>[4]</sup> Fetiform teratoma has a favorable prognosis. Unfortunately, though in most cases, they are benign, 2% of mature cystic

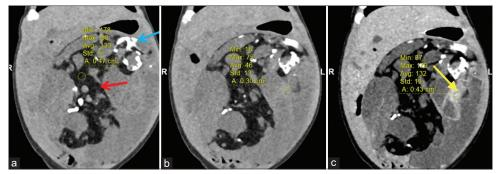

Figure 2: (a and b) Computed tomography images in coronal plane shows (red arrow) fat components, (blue arrow) coarse chunky calcifications in plain images and (c) venous phase images shows solid enhancing areas (yellow arrow).

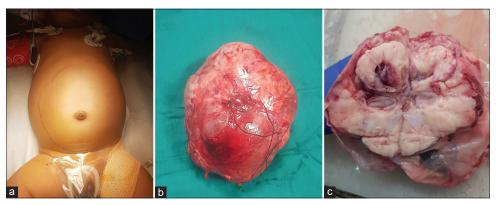

Figure 3: Clinical picture of the distended abdomen (a) tumor in toto (b) and (c) cuts section of the tumor.

teratomas are malignant. In addition, 10% of the lesions may recur following resection.<sup>[5]</sup> Therefore, total tumor excision is indicated, followed by constant surveillance.

#### CONCLUSION

Fetiform teratoma is a rare form of highly differentiated teratoma resembling a malformed fetus. During the evaluation of fetiform teratoma; the presence of immature neuroepithelial elements needs to be addressed due to its malignant potential. It also needs to be differentiated from fetus-in-fetu and life-threatening conditions like ectopic pregnancy if it is female of reproductive age. Age, gender and beta-HCG correlation need to be done to clinch the diagnosis.

#### **TEACHING POINTS**

- 1. A young female in the reproductive age group, welldifferentiated elements resembling homunculus, arising from ovaries, and fetiform teratoma should be ruled out.
- A male infant with a well-differentiated retroperitoneal mass resembling a malformed fetus with internal organs, vertebral body-like structures, fetus-in-fetu should be ruled out.
- Close differentials of ectopic pregnancy to be ruled out by beta-HCG levels and chorionic villus in HPE.

#### DIFFERENTIAL DIAGNOSIS

- Fetus-in-fetu
- Lipoblastoma.

#### **MCQs**

- Teratoma with vertebral body-like elements in retroperitoneum?
  - a. Fetiform teratoma
  - b. Fetus-in-fetu

- Ectopic pregnancy
- Neuroblastoma

# Answer Key: b

- 2. Post-operative tissue analysis exhibits heterozygosity of mass lesion from host tissue, diagnosis is?
  - a. Ectopic pregnancy
  - b. Fetus-in-fetu
  - c. Fetiform teratoma
  - d. Neuroblastoma

# Answer Key: c

- 3. Histopathological analysis of mass lesions from the ovary revealed chorionic villus within with elevated beta-HCG levels; what is the most likely diagnosis?
  - Ectopic pregnancy
  - b. Fetus-in-fetu
  - c. Fetiform teratoma
  - d. Ectopic pregnancy

# Answer Key: d

# Declaration of patient consent

Patient's consent not required as patients identity is not disclosed or compromised.

### Financial support and sponsorship

Nil.

# **Conflicts of interest**

There are no conflicts of interest.

# Use of artificial intelligence (AI)-assisted technology for manuscript preparation

The author(s) confirms that there was no use of artificial intelligence (AI)-assisted technology for assisting in the writing or editing of the manuscript and no images were manipulated using AI.

# **REFERENCES**

- Al Wadi KA, Mal HA, Ur Rahman MA, Abuzaid M, Abu-Zaid A. Ovarian fetiform teratoma in a 17-year-old adolescent girl. Cureus 2021;13:e15644.
- Erciyestepe SG, Turan H, Kahramanoglu I. A rare form of dermoid cyst: A fetiform teratoma. Obstet Gynecol Cases Rev 2020;7:157.
- Faizi FR, Rasouly N, Aien MT. Fetus in fetu or fetiform

- teratoma? Report of two cases. J Pediatr Surg Case Rep 2020;61:101605.
- Greenberg JA, Clancy TE. Fetiform teratoma (homunculus). Rev Obstet Gynecol 2008;1:95-6.
- Rogers EM, Allen L, Kives S. The recurrence rate of ovarian dermoid cysts in pediatric and adolescent girls. J Pediatr Adolesc Gynecol 2014;27:222-6.

How to cite this article: Rajesh SP, Arunachalam VK, Gunasekaran K, Nagarajan K. Retroperitoneal homunculus lesion in a newborn male. Case Rep Clin Radiol, doi: 10.25259/CRCR\_115\_2023