



Case Reports in Clinical Radiology



Case Report Retrograde jejunogastric intussusception

V. Senthilvelmurugan¹, N. Raam Prasanth¹, K. Arivarasan², S. Aravinth Raj¹

Departments of 1Radiodiagnosis and 2Medical Gastroenterology, Kauvery Hospital, Trichy, Tamil Nadu, India.

*Corresponding author:

V. Senthilvelmurugan, Department of Radiodiagnosis, Kauvery Hospital, Trichy, Tamil Nadu, India.

drsenthilvelmuruganrd@gmail. com

Received: 30 August 2023 Accepted: 17 October 2023 EPub Ahead of Print: 22 November 2023 Published: 31 January 2024

DOI 10.25259/CRCR_146_2023

Quick Response Code:



ABSTRACT

Retrograde intussusception pertains to the invagination of the intussusceptum in a direction opposite to normal peristalsis. Jejunogastric intussusception (JGI) is an infrequent complication linked to procedures such as gastrojejunostomy, Billroth II gastrectomy, and Roux-en-Y anastomosis. There are four types of JGI based on the type of intussuscepted bowel loop and two types based on clinical presentation. In its acute form, JGI presents as severe intestinal blockage, a mass in the left hypochondriac region, and the occurrence of hematemesis. In a chronic situation, it leads to the recurrent episodes of feeling full in the upper abdomen and experiencing vomiting because of intermittent and reversible intussusception. The gold standard investigation for diagnosis is a contrast-enhanced computed tomography (CECT) scan. Here, we describe a case of retrograde JGI in a patient who presented with the complaints of hematemesis. The CECT scan revealed the invagination of jejunal bowel loops into the stomach. This condition was treated surgically.

Keywords: Retrograde jejunogastric intussusception, Contrast-enhanced computed tomography, Gastrojejunostomy, Hematemesis, Upper gastrointestinal bleed

INTRODUCTION

Retrograde intussusception is characterized by the intussusceptum invaginating in an antiperistaltic or proximal direction, in contrast to the typical peristaltic or distal direction.^[1,2] Jejunogastric intussusception (JGI) is a rare complication associated with gastrojejunostomy, Billroth II gastrectomy, and Roux-en-Y anastomosis. For diagnostic purposes, a Contrast-enhanced computed tomography (CECT) scan is the preferred imaging method. Upper gastrointestinal (UGI) endoscopy can also aid in both diagnosis and treatment by reducing intussusception.^[3] In this case, we present a patient with a history of truncal vagotomy and posterior gastrojejunostomy who presented with hematemesis. A CECT scan revealed the invagination of jejunal bowel loops into the stomach. The patient was successfully treated through surgical intervention.

CASE PRESENTATION

A 65-year-old man arrived with an abrupt onset of intense abdominal pain, along with several instances of coffee-brown-colored vomiting (approximately six to seven episodes). There was no history of fever or melena, and he had not experienced similar complaints in the past. Fourteen years ago, the patient underwent a truncal vagotomy with posterior gastrojejunostomy surgery to treat gastric outlet obstruction.

This is an open-access article distributed under the terms of the Creative Commons Attribution-Non Commercial-Share Alike 4.0 License, which allows others to remix, transform, and build upon the work non-commercially, as long as the author is credited and the new creations are licensed under the identical terms. ©2024 Published by Scientific Scholar on behalf of Case Reports in Clinical Radiology

Upon examination, the patient appeared thin and drowsy but was responsive to oral commands. His vital signs were within normal range, and further investigation was planned, beginning with an UGI endoscopy.

The UGI endoscopy revealed a mass lesion located near the greater curvature of the stomach [Figure 1]. Subsequently, a CECT abdomen was conducted for a more detailed evaluation. The computed tomography (CT) scan revealed the intraluminal projection of jejunal bowel loops, including the mesentery and mesenteric vessels, into the stomach along the greater curvature [Figures 2 and 3]. This discovery aligned with the diagnosis of retrograde JGI, where the intussuscepted portion involved the efferent loop of the jejunum. The patient was scheduled for laparoscopic reduction of the JGI, along with jejunopexy. The intussuscepted portion of the efferent loop of the jejunum extended up to the proximal stomach, and manual reduction was successfully performed.

DISCUSSION

The term "retrograde intussusception" (or invagination) was first introduced by John Hunter to describe an unusual scenario, in which the intussusceptum invaginates in an antiperistaltic or proximal direction, as opposed to the more common peristaltic or distal direction.^[3,4] JGI is a rare complication associated with procedures such as gastrojejunostomy, Billroth II gastrectomy, and Roux-en-Y anastomosis. Since its initial description in a patient who had undergone gastrojejunostomy, there have been fewer than 200 reported cases.^[1,2]

JGI can be categorized into four distinct types depending on the loop that is intussuscepted:

- Type I: Antegrade or afferent loop intussusception
- Type II: Retrograde or efferent loop intussusception
- Type III: A combination of both
- Type IV: Intussusception following partial gastrectomy.^[1-3]

Efferent loop JGI represents about 80% of cases, including the present one, whereas the remaining 20% encompass other types.^[5] The precise mechanism behind JGI remains inadequately elucidated, with various functional and mechanical factors suggested but not proven. Suggested factors include antiperistalsis occurring during vomiting, adhesions that result in the bowels becoming twisted, bowel expansion subsequent to gastrectomy, jejunitis causing peristalsis to reverse, the shortening of the mesentery in the jejunal loop, constriction of the jejunum, leading to blockage that promotes antiperistalsis, an extended afferent loop, irregular motility causing spasms in the jejunum, heightened the mobility of the efferent loop, and adhesions that lead to the intussusception of a mobile segment into a fixed one. In addition, it has been proposed that increased intra-abdominal pressure,

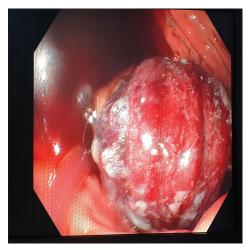

Figure 1: Endoscopic image shows mass lesion in stomach.

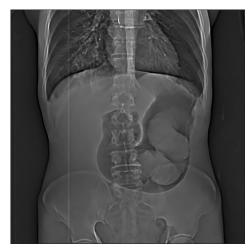

Figure 2: Topogram shows distended stomach gas shadow with intraluminal mass consistent with bowel loops.

particularly in a dilated and weakened stomach after vagotomy, and retrograde peristalsis may also contribute to these occurrences.^[1-3]

JGI manifests in two distinct clinical presentations. In the acute variant, it involves the imprisonment and constriction of the intussuscepted loop, leading to intense epigastric pain, vomiting, and hematemesis. The vomit initially appears clear but turns coffee-colored, with later massive hematemesis.^[1,2] In the chronic form, individuals go through recurrent bouts of feeling full in the upper abdomen and experiencing vomiting due to intermittent and reversible intussusception. In approximately half of the cases, a noticeable lump in the abdomen may be detected. It's crucial to bear in mind that the sudden onset of epigastric pain, vomiting, hematemesis, and the presence of a palpable abdominal lump in a patient

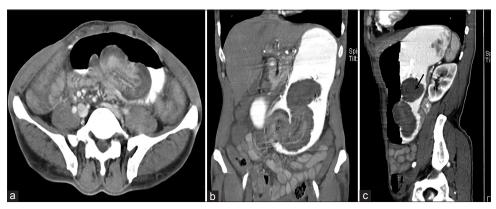

Figure 3: Contrast-enhanced computed tomography (a) axial and (b) coronal sections show intraluminal projection of jejunal bowel loops along with mesenteric vessels into stomach and (c) sagittal section shows Target sign (black arrow) consistent with intussusception.

with a prior history of gastric surgery may suggest the presence of $JGI.^{[2]}$

Diagnostic methods encompass an abdominal X-ray, which has the potential to reveal an enlarged stomach containing a uniform mass. When employing water-soluble contrast for UGI examinations, one can observe a distinctive "coiled-spring" appearance of the jejunal intussusception within the stomach. Ultrasonography, on the other hand, exhibits an intragastric tubular mass characterized by peristaltic movement. CT scans offer insight into intragastric intussusception.^[4] In addition, UGI endoscopy can serve both diagnostic and therapeutic purposes when addressing intussusception. Surgical intervention often becomes necessary upon diagnosis due to the difficulty in predicting whether the condition will resolve spontaneously or progress to gangrene.^[1,2] Surgical options encompass reduction as a standalone procedure, mesentery plication within the intussusception area, anchoring the efferent loop to adjacent tissues such as the transverse mesocolon, colon, stomach, or parietal wall, or conversion to a Billroth I anastomosis. In cases involving gangrenous small intestine, resection of the affected segment remains the sole viable option.

DIFFERENTIAL DIAGNOSIS

- 1. Gastric volvulus
- 2. Gastric tumors

CONCLUSION

Retrograde JGI is an infrequent but acknowledged complication that may arise following gastrojejunostomy and Billroth II reconstruction. Early diagnosis is vital to prevent morbidity and mortality, demanding a high level of suspicion. Radiologists play a pivotal role in distinguishing this condition from postoperative internal hernias, enabling swift intervention to avert catastrophic infarction of the intussuscepted intestinal loop. Surgical treatment typically alleviates symptoms and can be lifesaving in acute cases.

TEACHING POINTS

- Rare but recognizable: Jejunogastric intussusception is indeed a rare condition, but it should be kept in mind when evaluating patients who present with abdominal pain, vomiting, and a history of prior gastric surgery or gastrojejunostomy
- 2. Clinical suspicion: Physicians should maintain a high level of suspicion for jejunogastric intussusception in patients with a history of previous gastric surgery, especially when these patients develop symptoms such as vomiting, hematemesis, abdominal discomfort, and signs indicative of intestinal obstruction. Early recognition is crucial for timely intervention
- 3. Imaging importance: Radiological imaging, which includes abdominal X-rays and contrast-enhanced computed tomography scans, plays a pivotal role in both diagnosing and localizing the intussusception. These imaging modalities are instrumental in guiding healthcare professionals to implement the most appropriate management strategy.

MCQs

- 1. JGI occurs most commonly after which condition
 - a. Infective etiology
 - b. Post-operative
 - c. Trauma

d. Idiopathic

Answer Key: b

2. The most common type of JGI is

- a. Afferent loop intussusception
- b. Efferent loop intussusception
- c. Combined form
- d. Intussusception after gastrectomy

Answer Key: b

- 3. Investigation of choice for JGI is
 - a. Endoscopy
 - b. Barium meal
 - c. Contrast-enhanced CT scan
 - d. PET CT scan

Answer Key: c

Ethical approval

Institutional Review Board approval is not required.

Declaration of patient consent

The authors certify that they have obtained all appropriate patient consent.

Financial support and sponsorship

Nil.

Conflicts of interest

There are no conflicts of interest.

Use of artificial intelligence (AI)-assisted technology for manuscript preparation

The authors confirm that there was no use of Artificial Intelligence (AI)-Assisted Technology for assisting in the writing or editing of the manuscript and no images were manipulated using AI.

REFERENCES

- 1. Cipe G, Malya FU, Hasbahceci M, Ersoy YE, Karatepe O, Muslumanoglu M. Jejunogastric intussusception: A rare complication of gastric surgery. Case Rep Surg 2013;2013:838360.
- 2. Wisoff CP. Jejunogastric intussusception. Radiology 1953;61:363-7.
- Hammond N, Miller FH, Dynes M. Intussusception into the enteroanastomosis after Billroth II gastrectomy and Rouxen-Y jejunostomy: Sonographic and CT findings. AJR Am J Roentgenol 2001;177:624-6.
- 4. Simper SC, Erzinger JM, McKinlay RD, Smith SC. Retrograde (reverse) jejunal intussusception might not be such a rare problem: A single group's experience of 23 cases. Surg Obes Relat Dis 2008;4:77-83.
- Mason LB, Williams RW, Marshburn ET. Retrograde jejunogastric intussusception following gastrectomy. Arch Surg 1960;81:485-91.

How to cite this article: Senthilvelmurugan V, Raam Prasanth N, Arivarasan K, Aravinth Raj S. Retrograde jejunogastric intussusception. Case Rep Clin Radiol. 2024;2:53-6. doi:10.25259/CRCR_146_2023