



Case Report

**Case Reports in Clinical Radiology** 



# Primary pulmonary osteosarcoma: A rare malignancy of the lung with histopathologic correlation

Anitha Mandava<sup>1</sup>, Rohit Yalamanchili<sup>1</sup>, Suseela Kodandapani<sup>2</sup>, Veeraiah Koppula<sup>1</sup>

Departments of 1Radiodiagnosis and 2Pathology, Basavatarakam Indo American Cancer Hospital and Research Institute, Hyderabad, Telangana, India.

#### \*Corresponding author:

Anitha Mandava, Department of Radiodiagnosis, Basavatarakam Indo American Cancer Hospital and Research Institute, Hyderabad, Telangana, India.

#### kanisri@gmail.com

Received: 13 November 2023 Accepted: 11 December 2023 EPub Ahead of Print: 03 February 2024 Published: 06 February 2025

**DOI** 10.25259/CRCR\_176\_2023

Quick Response Code:



## ABSTRACT

Primary pulmonary osteosarcoma (PPO) is an uncommon aggressive mesenchymal neoplasm of the lung characterized by the production of osteoid matrix. Calcified metastases from osteosarcoma of bone are more common in the lung rather than PPOs, and the differentiation between these two entities is important for the management. The diagnosis of PPO requires exclusion of primary osteosarcoma elsewhere in the body and also histopathological confirmation. We report a case of primary osteosarcoma of the lung with a brief review of literature.

Keywords: Primary pulmonary osteosarcoma, Computed tomography, F-18 FDG PET-CT

# INTRODUCTION

Primary pulmonary osteosarcoma (PPO) is a rare osteoid producing mesenchymal neoplasm of the lung. We report the imaging features in a case of PPO with histopathological correlation.

## **CASE REPORT**

A 64-year-old man presenting with chest pain and breathlessness was referred for a chest radiograph and whole body 18 F-Fluorodeoxyglucose (FDG) positron emission tomography-computed tomography (PET/CT). Chest radiograph revealed diffuse haziness with inhomogeneous lobulated dense opacities in the right hemithorax. Contrast-enhanced computed tomography (CECT) of the chest revealed a large heterogeneously enhancing soft-tissue mass with dense irregular internal ossifications (HU >1000) in the right lung. Bilateral pleural effusions, mild pericardial effusion, along with passive collapse of the right lung, are shown in Figure 1. 18 F-FDG PET/CT revealed a large hypermetabolic mass in the right lung [Figure 2]. Since no other primary lesion was seen on PET/CT, a probable diagnosis of primary pulmonary osteosarcoma (PPO) was given. CT-guided biopsy of the mass was performed; histopathology and immunohistochemistry confirmed the diagnosis of osteosarcoma [Figure 3]. The patient developed massive pericardial effusion and expired within a month.

## DISCUSSION

PPO is a highly unusual malignant extraskeletal osteosarcoma (ESOS) arising in the lung. ESOSs are rare soft-tissue neoplasms characterized by the production of osteoid or chondroid

This is an open-access article distributed under the terms of the Creative Commons Attribution-Non Commercial-Share Alike 4.0 License, which allows others to remix, transform, and build upon the work non-commercially, as long as the author is credited and the new creations are licensed under the identical terms. ©2025 Published by Scientific Scholar on behalf of Case Reports in Clinical Radiology

matrix without any attachment to bones.<sup>[1]</sup> ESOS most frequently occurs in the soft tissues of lower and upper limbs, followed by the retroperitoneum.<sup>[1]</sup> However, unusual locations of ESOS include lung, breast, brain,

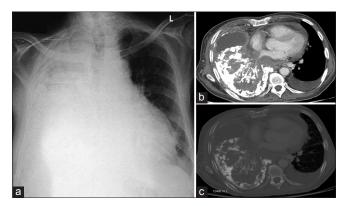

**Figure 1:** (a) Chest radiograph shows diffuse haziness of the right hemithorax with variably dense lobulated opacity silhouetting the right cardiac border and right hemidiaphragm. (b and c) Axial contrast-enhanced soft tissue and bone window computed tomography images show large heterogeneously enhancing soft-tissue mass with dense ossifications encasing the right hilar structures, infiltrating the pleura, pericardium, and mediastinum with mild left pleural and pericardial effusions.

esophagus, gallbladder, liver, kidney, larynx, parotid gland, small bowel, mesentery, and uterus.<sup>[1]</sup> Although lung is the most common site of metastases for osteosarcomas of bone, primary osteosarcoma of lung is extremely rare, with an incidence of only 0.01%.<sup>[2]</sup> The first case of PPO was described by Greenspan in 1933, and since then, <30 cases are documented in the literature.<sup>[2,3]</sup> We report a case of PPO diagnosed on CT, confirmed by PET/CT and histopathology, with a brief review of the literature.

PPO is usually seen in patients above 60 years of age with a slight male preponderance.<sup>[2,4]</sup> Patients are initially asymptomatic, and as the tumor grows large, they present late with non-specific symptoms due to the mass effect, compression, and invasion of the adjacent structures by the tumor. The most common presenting symptoms are cough, chest pain, dyspnea, fever, chills, and paresthesias of upper limbs, and in a rare instance, pneumothorax was reported at presentation.<sup>[2,3,5,6]</sup>

PPO can originate from any tissue in the lung including cartilaginous bronchial rings, reticuloendothelial tissue, fibrous stroma, mesenchymal tissue, old ossified focus of infection, and, rarely, the pulmonary artery.<sup>[6,7]</sup> Prior exposure to local radiation, asbestos and aluminum dust,

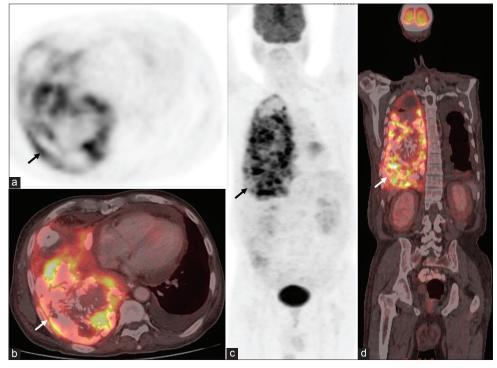

**Figure 2:** (a-b) Axial chest positron emission tomography (PET) and fusion PET/computed tomography (CT) images show hypermetabolic mass with calcifications/ossifications in right lung (arrows). Left pleural effusion is also seen. (c-d) Whole body PET and fusion PET/CT images show the right lung lesion (arrows). No other malignant lesion is seen.

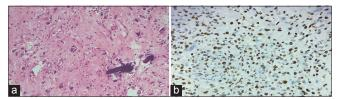

**Figure 3:** (a) Hematoxylin and eosin stain ×40: The tumor cells show densely eosinophilic cytoplasm resembling osteoblasts along with thin, lace-like osteoid suggestive of osteosarcoma. (b) Immunohistochemistry: Special AT-rich sequence-binding protein 2 ×100 stain shows nuclear positivity confirming the diagnosis.

chemotherapy, pulmonary tuberculosis, and trauma have all been implicated in the pathogenesis of PPO, while focal pulmonary inflammation leading to tumorigenesis has been postulated to be the mechanism.<sup>[3]</sup>

The histologic diagnosis of PPO is characterized by the presence of osteoid matrix or immature bone formed by the proliferating anaplastic spindle cells. Three diagnostic criteria have been described for a lung malignancy to be considered as PPO.<sup>[2,4]</sup>

- 1. The presence of a uniform pattern of sarcomatous tissue in the tumor without any mixed mesenchymal tissue
- 2. Production of bone or osteoid matrix by the tumor
- 3. Exclusion of primary bone tumors elsewhere in the body.

Radiologically, PPO is most often seen as a large soft-tissue mass with areas of mineralization. Chest CT scan showing large tumors in the lung with a median size of 8 cm or more with calcification or ossification and malignant features such as mediastinal invasion, lymphadenopathy, pleural invasion/ thickening/effusion strongly hints at the possibility of osteosarcoma.<sup>[3]</sup> These calcified lesions show intense uptake of the radiotracer Technetium 99m-methyl diphosphonate, and hence, bone scintigraphy is helpful in these cases to rule out primary skeletal osteosarcomas.<sup>[5,8,9]</sup> Gu *et al.* reported

similar avid uptake of F-18 FDG in a case of PPO; therefore, whole-body F-18 FDG PET/CT is useful in characterizing the primary lung lesion and, at the same time, excluding skeletal or ESOS.<sup>[10]</sup>

PPO has an extremely poor prognosis as it is generally detected late and most patients die within a year of diagnosis.<sup>[9]</sup> PPO is not amenable to chemotherapy and radiation; therefore, complete surgical resection is the only option for management.

There are no specific radiological features to identify PPO; hence, it is important to confirm the diagnosis by CT-guided needle biopsy.

#### DIFFERENTIAL DIAGNOSIS

Radiological differential diagnosis of calcified lung lesions includes benign lesions such as calcified granulomas and hamartomas or malignant lesions such as primary lung cancers, pulmonary sarcomas, pulmonary carcinoid tumors, and lung metastases from osteogenic or chondrogenic sarcomas [Table 1].<sup>[2,5,7,9]</sup>

#### CONCLUSION

The definitive diagnosis of PPO is made by correlating both histopathological and radiological findings, and in lung lesions with osteoid or bone matrix, primary skeletal or extraskeletal malignancy metastasizing to the lung should be excluded.

## **TEACHING POINTS**

- 1. The size of the malignant mass is the single most important prognostic factor in the management of PPO and tumors measuring more than 5 cm have adverse prognosis.
- 2. Malignant lung mass with osteoid matrix on CT scan of the chest is suggestive of PPO and histopathological confirmation, bone scintigraphy, and/or whole-body PET/CT are required for definitive diagnosis.

Table 1: Differential diagnosis of lung lesion with calcifications.		
Lung lesion with calcifications	Clinical features	Imaging features and management
Primary pulmonary osteosarcoma	Usually seen in older adults, above 60 years of age with a slight male preponderance	Primary lesion is in lung. Surgery is the only curative option. Poor response to therapy.
Lung metastases from osteosarcoma of bone	Usually seen in children and young adults	Primary lesion is in skeleton, usually long bones.
Carcinoma lung with calcification	Usually seen in adults, above 40 years of age	Primary lesion is in lung. Amenable to multimodality treatment.
Granulomatous lesions with calcification	Adults	Benign lesions with good prognosis.

#### MCQs

- 1. Thoracic extraskeletal osteosarcomas can occur only in
- a. Lung
- b. Mediastinum
- c. Pleura and chest wall
- d. All of the above

Answer Key: d

- 2. 18FDG PET/CT scan in PPO shows
- a. Increased uptake in the lesion
- b. No uptake in the lesion
- c. Increased uptake in the lesion, not specific for the diagnosis, needs histopathological correlation
- d. None of the above
- Answer Key: c
- 3. In regard to the management of PPO the following statement is correct?
- a. PPO responds to chemotherapy
- b. Small lesions are amenable to radiation therapy
- c. Median age of death after diagnosis is less than a year
- d. Recurrences are not seen after surgery

Answer Key: c

Ethical approval: Institutional Review Board approval is not required.

**Declaration of patient consent:** Patient's consent not required as patients identity is not disclosed or compromised.

Financial support and sponsorship: Nil.

**Conflicts of interest:** There are no conflicts of interest.

Use of artificial intelligence (AI)-assisted technology for manuscript preparation: The authors confirm that there was no use of artificial intelligence (AI)-assisted technology for assisting in the writing or editing of the manuscript and no images were manipulated using AI.

#### REFERENCES

- Ahmed SA, Mohammed U, Garba ES, Calvin B, Shehu MS. Primary mesenteric extraskeletal osteosarcoma. Niger J Basic Clin Sci 2013;10:95-7.
- Karfis EA, Karaiskos T, Cheva A, Georgios E, Drossos GE. Primary extraosseous osteosarcoma of the lung. Acta Oncol 2010;49:114-6.
- 3. Qian J, Zhang XY, Gu P, Shao JC, Han BH, Wang HM. Primary thoracic extraskeletal osteosarcoma: A case report and literature review. J Thorac Dis 2017;9:E1088-95.
- 4. Allan CJ, Soule EH. Osteogenic sarcoma of the somatic soft tissues: Clinicopathologic study of 26 cases and review of literature. Cancer 1971;27:1121-33.
- 5. Sasaki K, Nakano K, Harada H, Yamashita Y, Taniyama K, A case of pneumothorax due to primary pulmonary osteosarcoma-when a common disease coincides with an unexpected cause. Jpn J Lung Cancer 2015;55:108-12.
- 6. Reingold IM, Amromin GD. Extraosseous osteosarcoma of the lung. Cancer 1971;28:491-8.
- 7. Magishi K, Yoshida H, Izumi Y, Ishikawa N, Kubota H. Primary osteosarcoma of the lung: Report of a case. Surg Today 2004;34:150-2.
- Petersen M. Radionuclide detection of primary pulmonary osteogenic sarcoma: A case report and review of the literature. J Nucl Med 1990;31:1110-4.
- Kadowaki T, Hamada H, Yokoyama A, Katayama H, Abe M, Nishimura K. Two cases of primary pulmonary osteosarcoma. Intern Med 2005;44:632-7.
- Gu T, Shi H, Xiu Y, Gu Y. Primary pulmonary osteosarcoma: PET/ CT and SPECT/CT findings. Clin Nucl Med 2011;36:e209-12.

**How to cite this article:** Mandava A, Yalamanchili R, Kodandapani S, Koppula V. Primary pulmonary osteosarcoma: A rare malignancy of the lung with histopathologic correlation. Case Rep Clin Radiol. 2025;3:67-70. doi: 10.25259/CRCR\_176\_2023.