



## Case Reports in Clinical Radiology

Article in Press

Case Report

# Imaging in adult presentation of congenital intrapericardial diaphragmatic hernia

Aysha Tamanna<sup>1</sup>, Aruna R. Patil<sup>1</sup>, Shadab Alam<sup>1</sup>, Shrivalli Nandikur<sup>1</sup>

<sup>1</sup>Department of Radiology, Apollo Hospitals, Bengaluru, Karnataka, India.

#### \*Corresponding author:

Aruna R. Patil, Department of Radiology, Apollo Hospitals, Bengaluru, Karnataka, India.

dr.arunarpatil@gmail.com

Received: 04 January 2025 Accepted: 10 February 2025 EPub Ahead of Print: 17 April 2025 Published:

10.25259/CRCR\_3\_2025

**Quick Response Code:** 



#### **ABSTRACT**

Intrapericardial diaphragmatic hernia is a rare non-hiatal diaphragmatic hernia that occurs due to a traumatic or congenital defect in the pericardial portion of the central tendon of the diaphragm. It is characterized by the herniation of abdominal viscera into the pericardial cavity. A high index of suspicion and appropriate radiological investigations are key to diagnosis, as this condition can clinically mimic other gastrointestinal or cardiorespiratory conditions.

Keywords: Barium meal, Computed tomography, Intrapericardial diaphragmatic hernia

#### INTRODUCTION

Intrapericardial diaphragmatic hernia (IPDH) is a rare condition characterized by herniation of abdominal contents into the pericardial cavity, most commonly through a defect in the central tendon of the diaphragm. It can be traumatic, congenital, or very rarely iatrogenic. It is a rare complication of diaphragmatic rupture, occurring in <1% of cases. Congenital IPDH occurs due to developmental abnormality of the retrosternal septum transversum and is commonly encountered in children; however, they can be asymptomatic until adulthood. IPDH often presents with non-specific cardiorespiratory or gastrointestinal symptoms in adults. Timely diagnosis and intervention are necessary to avoid complications such as life-threatening necrosis, perforation of the herniated contents, and cardiac tamponade. The current patient is a 62-yearold male with a known case of chronic renal disease, presented with non-specific respiratory symptoms and was diagnosed to have IPDH on radiological investigations.

#### **CASE REPORT**

A 62-year-old male was referred to our institution with suspected sepsis and a history of cough, dyspnea, and fever for 4 days. The patient was a known case of chronic kidney disease on regular dialysis. On clinical evaluation, the patient was conscious and oriented. He was tachypneic (24 min) with oxygen saturation of 92% on room air. The patient exhibited fever (99.0°F), tachycardia (112 bpm), and low blood pressure (100/80 mmHg).

Posteroanterior chest radiograph [Figure 1] demonstrated an enlarged cardiac silhouette with airlucencies projecting over the cardiac shadow obliterating the left and right cardiac borders. A sharp interface with the adjacent lung was seen. Barium meal study [Figure 2] revealed herniation of the stomach into the thoracic cavity with the lateral view confirming its anterior location ruling out hiatal hernia. Herniated stomach showed organoaxial position without volvulus. Non-opacified small bowel loops were seen adjacent.

This is an open-access article distributed under the terms of the Creative Commons Attribution-Non Commercial-Share Alike 4.0 License, which allows others to remix, transform, and build upon the work non-commercially, as long as the author is credited and the new creations are licensed under the identical terms. ©2025 Published by Scientific Scholar on behalf of Case Reports in Clinical Radiology

Plain computed tomography (CT) study of the chest and upper abdomen [Figure 3] confirmed the presence of stomach

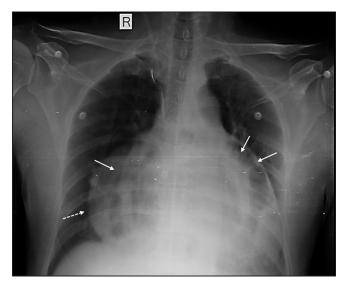

Figure 1: Posteroanterior chest radiograph showing enlarged cardiac silhouette with air-filled bowel loops projecting over the heart and superimposing the left and right cardiac borders (white arrows). Note sharp interface with the lung (white dotted arrow). R: Right.

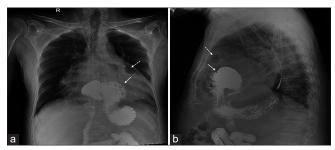

Figure 2: (a) Anteroposterior and (b) lateral views of upper gastrointestinal barium study showing supradiaphragmatic location of the stomach (solid white arrows) in the anterior mediastinum along with air-filled bowel loops (white dashed arrows).

and bowel loops herniating into the pericardial cavity. The contents were lined by smooth pericardium compressing and displacing the heart toward the left. Communication of bowel loops with the peritoneal cavity was seen, with no evidence of obstruction.

The patient denied any history of prior trauma or surgery. A diagnosis of adult presentation of congenital IPDH was made. Surgical repair of the IPDH was recommended, but the patient refused intervention. He was subsequently explained with possible complications in the future and discharged following medical management.

#### **DISCUSSION**

IPDH is an abnormal communication between the peritoneal cavity and the pericardium and is also referred to as peritoneopericardial diaphragmatic hernia. [1,2] It is the rarest type of non-hiatal diaphragmatic hernia[3] whose prevalence is unknown with only few case reports available in the literature. IPDH can occur from a traumatic or congenital diaphragmatic defect of the pericardial portion of the central tendon [Figure 4] or can be iatrogenic. [4] They usually present with non-specific cardiorespiratory or gastrointestinal complaints that can delay the diagnosis. [5,6] In adults, the presentation can be variable, from being asymptomatic to being symptomatic with associated complications, including visceral strangulation, ischemic bowel, or cardiac tamponade, indicating emergency intervention.<sup>[7]</sup> The time interval from the presumed origin of the IPDH to the time of diagnosis is quite variable for both traumatic and congenital etiologies.

Traumatic herniation usually results from a highforce blunt injury or penetrating trauma to the chest or abdomen. [8] A sudden rise in intra-abdominal pressure during blunt abdominal trauma results in diaphragmatic rupture that extends into the pericardium.[9] Since the pericardial diaphragm is a single, tightly fused layer, a

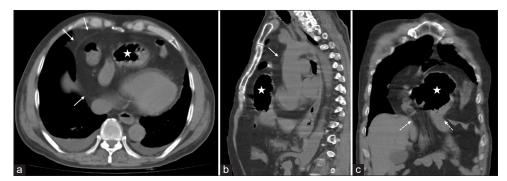

Figure 3: (a) Axial (b) sagittal and (c) coronal images of non-contrast computed tomography study of chest and upper abdomen shows the presence of air-filled stomach (white stars) and bowel loops herniating anterior to the cardia (Ca) lined by smooth pericardial layer (solid white arrows). Dashed white arrows demonstrate the central tendon defect.

laceration affects its entire thickness, permitting herniation without a sac.[8]

Congenital IPDH occurs due to a developmental failure of the septum transversum, creating a pericardio-peritoneal defect.[3,10] They can be highly symptomatic in newborns, with severe respiratory distress and cyanosis secondary to massive pleural effusion or pulmonary hypoplasia. [10] Congenital lesions may remain unnoticed and can manifest in adulthood[1,2] and hence, the lack of a history of trauma should not rule out IPDH.[8]

The key to diagnosis is a high index of suspicion coupled with the appropriate investigations. A chest X-ray in frontal and lateral views is used as the initial diagnostic tool, which reveals an enlarged cardiac silhouette due to extraneous bowel gas and heterogeneous opacities overlying the cardiac shadow depending on the abdominal content. The upper gastrointestinal barium study demonstrates opacification of intrapericardial bowel

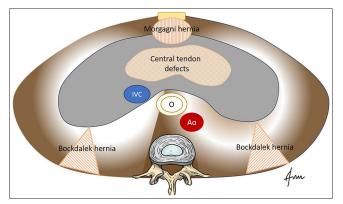

Figure 4: Illustration depicting the embryology of diaphragm with various hernial sites. IVC: Inferior vena cava, O: Oesophagus, Ao: Aorta.

loops located anteriorly within the confines of cardiac shadow; however, the diagnosis can remain unclear if only the omentum is herniated.[8] A CT scan is the most effective imaging technique for visualizing the herniated contents. The key to diagnosis is the demonstration of the pericardium surrounding the contents and mass effect on the cardiac structures. CT scan also aids in the diagnosis of associated complications which include strangulation resulting in perforation pericarditis, cardiac tamponade, and acute respiratory distress.

A close differential of IPDH is Morgagni's hernia, where the abdominal contents herniate into the anterior mediastinum through a congenital defect in the diaphragm known as the foramen of Morgagni [Figure 5]. It can be distinguished from IPDH by its lack of conformity with the pericardium.<sup>[8]</sup> Bochdalek hernias occur in the posterolateral aspect of the diaphragm commonly on the left side sparing the central portion and do not show continuity with the pericardial cavity. Hiatal hernias are posterior and central secondary to enlargement of the diaphragmatic hiatus and generally contain stomach as sliding or para esophageal presentations.

Prompt surgical reduction is mandatory to prevent secondary complications. A thoracic approach is recommended by most authors in cases of delayed IPDH, as this allows for easier removal of pericardial adhesions, whereas a transabdominal approach is preferred for surgical closure in acute presentations to provide good access to the tear in the diaphragm.[8]

#### **DIFFERENTIAL DIAGNOSIS**

Table 1 summarizes the differential diagnosis.

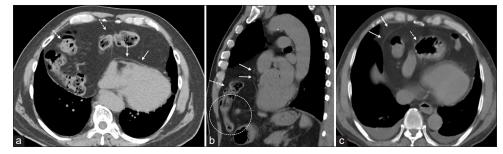

Figure 5: Plain computed tomography (a) axial and (b) sagittal section in a patient with Morgagni hernia demonstrating herniation of bowel (dashed white arrows) into the chest through the foramen of Morgagni (white circle). Note the herniation is anterior to the pericardium (solid white arrows). (c) In contrast to intrapericardial hernia where the contents (dashed white arrow) are within pericardium (solid white arrows)

Table 1: Differential diagnosis.	
Differential diagnosis	Differentiating features
Morgagni hernia	Lack of conformity of the herniated contents to the pericardium. Pneumopericardium after inducing pneumoperitoneum is not seen as in IPDH.
Pericardial effusion	Homogenous fluid collection within the pericardium with the absence of abdominal contents.
Esophago- pericardial fistula	Disrupted contour of esophageal wall with leak of oral contrast into the pericardial cavity. Pneumopericardium and pneumomediastinum demonstrate a "continuous diaphragm sign" on the chest radiograph. Hydropneumopericardium was also seen.
Pericardial cyst	Fluid-filled cystic lesion with smooth borders abutting the pericardium at cardiophrenic angle showing no connection with the abdominal viscera.
IPDH: Intra pericardial diaphragmatic hernia.	

#### **CONCLUSION**

IPDH is a rare type of diaphragmatic hernia that should be considered in the differential diagnosis when dealing with cases of anterior diaphragmatic hernia. This condition can be challenging to diagnose, as its clinical symptoms often overlap with those of more common conditions and can be non-specific.

## **TEACHING POINTS**

- IPDH is a rare type of non-hiatal hernia, where the abdominal viscera herniates into the pericardial cavity through a defect in the central tendon portion anterior diaphragm.
- IPDH can be traumatic, congenital, or rarely iatrogenic. Congenital IPDH usually presents in the perinatal period but can remain variably symptomatic in adults.
- Conformity of the herniated contents within the pericardial sac is the key to the diagnosis and differentiates it from Morgagni hernia.

#### **MCQs**

- What is the primary characteristic of an intrapericardial diaphragmatic hernia?
  - a. Herniation of abdominal organs through the posterior diaphragm into the pleural cavity
  - Herniation of abdominal organs into the pericardial sac
  - Herniation of the heart into the abdominal cavity
  - Herniation of the lungs into the pericardial sac

#### Answer key: b

- Which of the following is a potential complication of an intrapericardial diaphragmatic hernia?
  - a. Cardiac tamponade

- Acute pancreatitis
- Gastrointestinal bleeding
- d. Pulmonary embolism

### Answer key: a

- What is the most common diagnostic imaging method for detecting an intrapericardial diaphragmatic hernia?
  - MRI of the heart
  - b. Chest X-ray
  - Abdominal ultrasound
  - d. Cardiac catheterization

Answer key: b

Ethical approval: Institutional Review Board approval is not required.

**Declaration of patient consent:** The authors certify that they have obtained all appropriate patient consent.

Financial support and sponsorship: Nil.

**Conflicts of interest:** There are no conflicts of interest.

Use of artificial intelligence (AI)-assisted technology for manuscript preparation: The authors confirm that there was no use of artificial intelligence (AI)-assisted technology for assisting in the writing or editing of the manuscript, and no images were manipulated using AI.

#### REFERENCES

- Smith L, Lippert KM. Peritoneopericardial diaphragmatic hernia. Ann Surg 1958;148:798-804.
- El-Sherif A, ElMallah-S. A case of peritoneo-pericardial diaphragmatic hernia treated surgically. Thorax 1957;12:68-72.
- Wesselhoeft CW Jr., DeLuca FG. Neonatal Septum transversum diaphragmatic defects. Am J Surg 1984;147:481-5.
- Saito T, Yasui K, Kurahashi S, Komaya K, Ishiguro S, Arikawa T, et al. Intrapericardial diaphragmatic hernia into the pericardium after esophagectomy: A case report. Surg Case Rep 2018;4:94.
- Kakaje A, Mahfouz M, Chaban H. Asymptomatic congenital intrapericardial diaphragmatic hernia in a woman becoming symptomatic after childbirth. J Surg Case Rep 2019;2019:rjz281.
- Drafts BC, Chughtai HL, Entrikin DW. Iatrogenic intrapericardial diaphragmatic hernia diagnosed by cardiovascular magnetic resonance. J Cardiovasc Magn Reson 2010;12:3.
- Kovacich JC, Boyle EM Jr., Needle D, Maier RV. Iatrogenic intrapericardial diaphragmatic hernia associated with cardiac tamponade. J Trauma 2001;50:136-9.
- Cao Y, Cheng L, Xu C, Heshui S. Multimodality imaging of congenital intrapericardial diaphragmatic hernia. Radiol Cardiothorac Imaging 2024;6:e240137.
- Heiner JD, Harper HM, McArthur TJ. Intrapericardial diaphragmatic hernia. West J Emerg Med 2010;11:532-3.
- Wenzel DJ, Hamilton JD. Cross-sectional CT of strangulating intrapericardial diaphragmatic hernia. AJR Am J Roentgenol 2001;177:686-8.

How to cite this article: Tamanna A, Patil AR, Alam S, Nandikur S. Imaging in adult presentation of congenital intrapericardial diaphragmatic hernia. Case Rep Clin Radiol. doi: 10.25259/CRCR\_3\_2025