



Case Report

Case Reports in Clinical Radiology



A rare cause of solitary rib lytic lesion in adult – A case report

K. Nadanasadharam¹, S. Shanmuga Jayanthan¹, G. Rupesh¹, S. Shanmuga Hariharan²

Departments of ¹Radiology and ²Orthopedics, Meenakshi Hospital, Thanjavur, Tamil Nadu, India.

*Corresponding author:

K. Nadanasadharam, Department of Radiology, Meenakshi Hospital, Thanjavur, Tamil Nadu, India.

nadanasadharam912@gmail. com

Received: 03 April 2023 Accepted: 10 April 2023 EPub Ahead of Print: 09 May 2023 Published: 13 July 2024

DOI

10.25259/CRCR_50_2023

Quick Response Code:



ABSTRACT

Langerhans cell histiocytosis (LCH) is characterized by the proliferation of Langerhans cells, which can occur in single or multiple organ systems. The most common sites of involvement include skeletal system, central nervous system, lungs, skin, and lymph nodes. LCH involving the rib is one of the rarest site among adults. Herein, we report a case of a 40-year-old man with solitary LCH in posterior aspect of 4th rib.

Keywords: Langerhans cell histiocytosis, Solitary osteolytic rib lesion, Adult

INTRODUCTION

Langerhans cell histiocytosis (LCH), previously known as histiocytosis X, is a rare neoplastic disorder. It is characterized by abnormal proliferation of Langerhans cells, which are antigen presenting cells. It can involve single or multiple organ systems. Although, it is relatively more common in the pediatric age group, it can also occur in adults. In adults, skeletal involvement is common whereas isolated rib involvement is rare. Only a very few case reports on adult LCH with rib involvement is described in the literature.^[1] Herein, we report a rare case of LCH with solitary rib erosion in 40-year-old adult patient.

CASE REPORT

A 40-year-old male presented with complaints of pain in the right paraspinal region at the level of $4^{th}/5^{th}$ intercostal space for the past 4 months. No history of trauma was present. No significant medical or surgical history was present. On local examination, tenderness was present at the level of $4^{th}/5^{th}$ intercostal space. There were no complaints of fever, chills, and shortness of breath or paresthesias. The patient had normal vitals. The laboratory blood tests were within normal range.

Chest X-ray PA view showed a solitary lytic lesion in the posterior aspect of the right 4th rib [Figure 1]. Non-contrast computed tomography (CT) and contrast-enhanced CT of the chest showed a solitary osteolytic lesion with minimal soft-tissue component in the posterior aspect of the right 4th rib [Figure 2]. There was no abnormal finding on the lung, mediastinum, and visualized portion of the abdomen. There was no other bone involvement. Basic laboratory tests were within normal limits.

The differential diagnosis, in this case, included fibrous dysplasia, aneurysmal bone cyst, solitary metastases, plasmacytoma, and LCH. Ground glass matrix, which is characteristic of fibrous dysplasia, the most common lytic lesion of the rib, was absent in our case. Infection was ruled out, as

This is an open-access article distributed under the terms of the Creative Commons Attribution-Non Commercial-Share Alike 4.0 License, which allows others to remix, transform, and build upon the work non-commercially, as long as the author is credited and the new creations are licensed under the identical terms. ©2024 Published by Scientific Scholar on behalf of Case Reports in Clinical Radiology

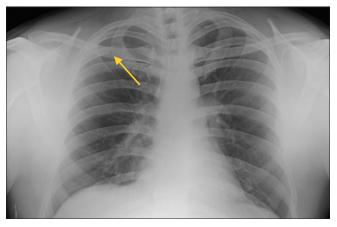

Figure 1: Chest X-ray PA view shows a solitary lytic lesion (yellow arrow) in the posterior aspect of the right 4th rib.

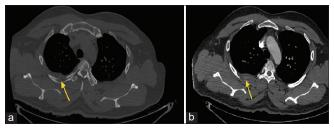

Figure 2: (a) Non-contract CT-chest shows a solitary osteolytic lesion (yellow arrow) in the posterior aspect of the right 4th rib. (b) Contrast-enhanced CT-chest shows minimal enhancing soft-tissue (yellow arrow) component adjacent to the osteolytic lesion. CT: computed tomography.

there was no clinical history of leukocytosis or fever and with the absence of inflammatory periosteal reaction on CT imaging. The aggressive appearance of the lytic lesion with a narrow zone of transition warranted the exclusion of malignancy (such as LCH, solitary metastasis, and plasmacytoma).

As there was only minimal soft-tissue component, rib resection was preferred over imaging-guided biopsy for better tissue yield and diagnosis. Hence, for confirmation of the diagnosis and to relieve the persistent pain which was not responding to analgesics, partial resection of the 4th and 5th rib was performed. The histologic findings showed the proliferation of histiocytes and eosinophilic infiltration [Figure 3]. The immunohistochemical stain was positive for S100 and CD1a, consistent with the diagnosis of LCH [Figure 3]. PET-CT was performed following the diagnosis of LCH, to rule out multi-systemic involvement, and solitary involvement was confirmed in PET-CT. The patient was referred to a higher center for further management.

DISCUSSION

LCH is a reactive and neoplastic proliferation of histiocytes – which are derived from dendritic cells – that exhibit antigenpresenting function (CD1a, S100, and CD207).^[2,3] The electron microscopy may reveal Birbeck granules, which are

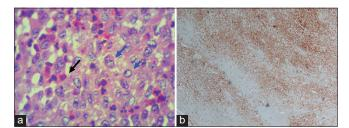

Figure 3: (a) H and E: Langerhans cell (blue arrow) is characterized by ellipsoid shaped nuclei with a central groove ("coffee bean"), irregular grooved nuclear membrane, vesicular chromatin, and prominent nucleoli which are surrounded by eosinophils (black arrow) (b) Langerhans cell histiocytosis, IHC: CD1a stain positive. H&E: Hematoxylin and eosin, IHC: Immunohistochemical.

characteristic.^[2] The etiopathogenesis of this disease remains unknown, although both neoplastic and immune mediated hypothesis of monoclonal proliferation of cells is postulated. LCH is a very rare disease with a reported incidence of 0.2– 2.0 cases per 100,000 children under 15 years old.^[4]

Although LCH can involve any organ, osseous involvement is the most common site of involvement in adults. The monostotic (single site) form of involvement is more common than the polyostotic (multiple sites) type. LCH affects mostly the axial skeleton, with more than 50% of cases occurring in the skull.^[5,6] The other sites in the descending order of involvement include: Long bones (17%), vertebrae (13%), pelvis (13%), and ribs (6%).^[7]

Long bone involvement is more common in children, whereas, in adults flat-bones, such as rib or mandible, are more commonly affected.^[6] In a study conducted by Islinger *et al.*,^[8] among 211 adults and 330 pediatric cases of LCH, it was noticed that skull lesions were more common in children and ribs were more commonly affected in adults.

Although plain radiography is usually the first step in the evaluation of the disease process, other imaging modalities such as CT, MRI, and bone scintigraphy better characterize bone lesions with higher sensitivity and specificity. Although MRI is more useful in the assessment of bone marrow and soft tissues, only a few studies have reported MRI findings of LCH in the skull, axial skeleton, and long bones in the literature.^[9] In addition, MRI examination of the thoracic region is not exempted from physiological movements and susceptible artifacts, and hence, CT is considered to be the imaging modality of choice in the evaluation of a rib lesion.

The imaging features of LCH can vary depending on the site of involvement and phase of the disease. Bone lesions usually present as single or multiple round or oval-shaped lytic lesions, with well-or ill-defined margins. Rib lesions are usually expansile and lytic which appear aggressive and are often associated with enhancing soft-tissue components. There may also be a pathological fracture at the corresponding site. On MRI, LCH usually shows intramedullary increased T2 signal and decreased T1 signal with often associated edema in the surrounding soft tissue. Cortical destruction is often the most common radiological finding of the involved bone in adults (53% of cases).^[9] Skull or vertebral body lesions may show punch-out defects or vertebral plana.

Treatment is mainly focused on the most evidently affected organ without proper assessment of other systems, which can lead to under-diagnosis or incomplete staging. Recently, Girschikofsky et al.^[10] and the histiocytosis association have developed a protocol for managing adult LCH with osseous involvement. For solitary lesions in bone, local treatment such as curettage or intralesional steroid injection would suffice whereas, for multifocal lesions in a single or multi-system involvement (i.e., two or more organ systems), systemic therapy should be considered. There is no standard first-line systemic therapy for LCH. Systemic therapy includes intralesional steroids, which may fasten the healing, radiotherapy, and chemotherapy. Intensive combination chemotherapy is indicated for an aggressive form of LCH. Drugs such as vinblastine, etoposide, cytarabine, and methotrexate are used as monotherapy or in combination for multi-systemic LCH. In cases of multifocal bone involvement, additionally, zoledronic acid is used.^[10] The outcomes of LCH depend on its presentation. Those with the disseminated disease will have a mean lifetime of 1-2 years. Those with solitary involvement do have a better prognosis, but their quality of life is reduced.^[7]

DIFFERENTIAL DIAGNOSIS

The differential diagnosis are listed in Table 1.

Table 1: Differential diagnosis.	
Differential diagnosis	Differentiating features
 Fibrous dysplasia Plasmacytoma 	 Expansile lytic lesion Characteristic ground glass matrix Well-defined, "punched-out" lytic lesions with associated extraosseous soft-tissue masses. Occurs between 40 and 80 years of age.
3. Lytic metastases	 Usually multiple lesions and spine is the most common location. Cortical destruction and periosteal reactions are characteristic.
4. Aneurysmal bone cyst	Expansile, eccentric lytic lesionOn CT and MRI characteristic fluid-fluid levels are present.
5. Osteomyelitis	 Endosteal scalloping, cortical erosion, or destruction occurs. In chronic or untreated cases, sequestrum, involucrum, and/or cloaca may be seen.

CT: Computed tomography, MRI: Magnetic resonance imaging

CONCLUSION

Although LCH with isolated rib involvement is very rare in the adult population, it should be considered in the differential diagnosis, due to its good prognosis with the early detection and appropriate treatment.

TEACHING POINTS

- 1. Isolated LCH of rib though rare in adults, it should be kept in differentials among other lytic lesions of ribs
- 2. Whole body PET-CT should be done as a routine screening to rule out multi-system involvement.

MCQs

- 1. All are markers of LCH except
 - a. S-100
 - b. CD 207
 - c. HLA B-27
 - d. CD 1a

Answer Key: c

- 2. DD for solitary lytic lesion includes all except
 - a. LCH
 - b. Metastasis
 - c. Osteoid osteoma
 - d. Plasmacytoma

Answer Key: c

- 3. Birbeck granules are characteristic of
 - a. Ewing's sarcoma
 - b. Metastasis
 - c. Osteomyelitis
 - d. LCH

Answer Key: d

Ethical approval

Institutional Review Board approval is not required/waived-off.

Declaration of patient consent

Patient's consent not required as patients identity is not disclosed or compromised.

Financial support and sponsorship

Nil.

Conflicts of interest

There are no conflicts of interest.

Use of artificial intelligence (AI)-assisted technology for manuscript preparation

The authors confirm that there was no use of artificial intelligence (AI)-assisted technology for assisting in the writing or editing of the manuscript and no images were manipulated using AI.

REFERENCES

- 1. Kim SH, Choi MY. Langerhans cell histiocytosis of the rib in an adult: A case report. Case Rep Oncol 2016;9:83-8.
- Azouz EM, Saigal G, Rodriguez MM, Podda A. Langerhan's cell histiocytosis: Pathology, imaging and treatment of skeletal involvement. Pediatr Radiol 2005;35:103-15.
- 3. Zaveri J, La Q, Yarmish G, Neuman J. More than just Langerhans cell histiocytosis: A radiologic review of histiocytic disorders. Radiographics 2014;34:2008-24.
- Prayer D, Grois N, Prosch H, Gadner H, Barkovich AJ. MR imaging presentation of intracranial disease associated with Langerhans cell histiocytosis. AJNR Am J Neuroradiol 2004;25:880-91.
- Stull MA, Kransdorf MJ, Devaney KO. Langerhans cell histiocytosis of bone. Radiographics 1992;12:801-23.
- Slater JM, Swarm OJ. Eosinophilic granuloma of bone. Med Pediatr Oncol 1980;8:151-64.
- 7. Baumgartner I, von Hochstetter A, Baumert B, Luetolf U,

Follath F. Langerhans'-cell histiocytosis in adults. Med Pediatr Oncol 1997;28:9-14.

- Islinger RB, Kuklo TR, Owens BD, Horan PJ, Choma TJ, Murphey MD, *et al.* Langerhans' cell histiocytosis in patients older than 21 years. Clin Orthop Relat Res 2000;379:231-5.
- Samet J, Weinstein J, Fayad LM. MRI and clinical features of Langerhans cell histiocytosis (LCH) in the pelvis and extremities: Can LCH really look like anything? Skeletal Radiol 2016;45:607-13.
- Girschikofsky M, Arico M, Castillo D, Chu A, Doberauer C, Fichter J, *et al.* Management of adult patients with Langerhans cell histiocytosis: Recommendations from an expert panel on behalf of EuroHistio-Net. Orphanet J Rare Dis 2013;8:72.

How to cite this article: Nadanasadharam K, Shanmuga Jayanthan S, Rupesh G, Shanmuga Hariharan S. A rare cause of solitary rib lytic lesion in adult – A case report. Case Rep Clin Radiol. 2024;2:99-102. doi: 10.25259/CRCR_50_2023